

Journal of Pharmaceutical Research International

**34(25B): 30-38, 2022; Article no.JPRI.85090** ISSN: 2456-9119 (Past name: British Journal of Pharmaceutical Research, Past ISSN: 2231-2919, NLM ID: 101631759)

# Effects of Bite Opening on Masseter and Geniohyoid Muscles: A Randomised Clinical Trial

K. R. Abiraj <sup>a≡\*</sup>, Reji Abraham <sup>b∞</sup>, B. N. Abin Mohammed <sup>c#</sup>, Reyas Y. Rasool <sup>c#</sup>, Fadhil Mohammed <sup>a≡</sup> and A. C. Mohammed Ihjas <sup>a≡</sup>

<sup>a</sup> Rajiv Gandhi University of Health Sciences, Karnataka, India. <sup>b</sup> Department of Orthodontics, Sri Hasanamba Dental College and Hospital, Hassan, Karnataka, India. <sup>c</sup> Department of Orthodontics, Noorul Islam College of Dental Sciences, NIMS Medicity, Neyyatinkara, Thiruvanthapuram, Kerala, India.

#### Authors' contributions

This work was carried out in collaboration among all authors. All authors read and approved the final manuscript.

#### Article Information

DOI: 10.9734/JPRI/2022/v34i25B35958

#### **Open Peer Review History:**

This journal follows the Advanced Open Peer Review policy. Identity of the Reviewers, Editor(s) and additional Reviewers, peer review comments, different versions of the manuscript, comments of the editors, etc are available here: https://www.sdiarticle5.com/review-history/85090

Original Research Article

Received 10 January 2022 Accepted 16 March 2022 Published 19 March 2022

# ABSTRACT

**Objective:** To evaluate the effects of anterior bite plane on the masseter and geniohyoid muscle thickness.

**Materials and Methods:** 14 subjects who needed bite opening were allocated as a single group with mean age of  $17.4 \pm 3.4$  years and mean overbite of  $5.3 \pm 0.2$  was treated with a fixed anterior bite plane (ABT). The pre-treatment (T1) and post-treatment results (T2) was compared to study the effect of Bite opening. The ultrasonographic imaging was used to evaluate masseter muscle thickness (clenched and relaxed) and geniohyoid muscle thickness.

**Results:** The study showed, the right masseter muscle thickness (RMT) in (R) at T1 was 8.68 ± 1.13 mm, T2 was 7.68 ± 1.14 mm and in (C)  $0.72 \pm 1.39$  mm and  $9.86 \pm 1.35$  mm respectively While left muscle thickness (LMT) was at 8.54 ± 1.3 mm and 7.68 ± 1.3 mm respectively. The mean geniohyoid muscle thickness before treatment was 6.58 ±0.69 mm and after treatment was 7.40 ± 0.69 mm with an increase in thickness of 0.8 ±0.04 mm.

**Conclusion:** Bite opening procedure influence the muscles thickness, with reduction of masseter muscle thickness and increase in geniohyoid muscle thickness.

<sup>#</sup>Senior Lecturer;

<sup>&</sup>lt;sup>■</sup>Consultant Orthodontist;

<sup>&</sup>lt;sup>e</sup>Professor and Head;

<sup>\*</sup>Corresponding author: E-mail: abirajkr@gmail.com;

Keywords: Ultrasonography; neck muscles; geniohyoid muscle; masticatory muscles; masseter muscle; anterior bite plane; overbite; deep bite.

## **1. INTRODUCTION**

Deep overbite is considered to be a common malocclusion which refers to the increased overlap of maxillary anteriors over mandibular anteriors beyond 30– 40% [1]. In orthodontics, different techniques are used for deep bite correction. Treatment must be carefully planned for each patient, based on the etiology of malocclusion. Relapse occurs when no accurate identification of the etiologic factors is performed [2].

Management of deepbite becomes more difficult with the existence of, or the increased severity of, an underlying skeletal discrepancy. Nonsurgical correction of a deep bite includes molar extrusion, incisor intrusion, or a combination of both, [3,4] with a general understanding that intrusion of teeth is more difficult than extrusion.

Common method used to correct deep bite includes the use of anterior bite plane [5] that may affect the various muscles of the jaw. An increase in the vertical dimension may lead to some changes in the orofacial structures. It is stated that such changes in vertical dimension alter the length of the main jaw elevator muscles and the position of the mandibular head in the fossa temporalis. Thus, they may affect the masticatory function, resulting in the bite force values [6].

A study by Lindauer et al. stated that the changes in vertical jaw opening affect the relative contributions of masticatory muscles for bite force production. When bite force was consistent, electromyographic activity increased per unit of force production was relatively high at the smaller degrees of jaw opening [7,8,9].

Various methods could be used to study the activity of muscles [10]. One of the methods is the use of ultrasound scanning. This method enables dynamic visualization of the muscles of the head and neck [11,12]. This method is also considered to be the accurate and rapid method for measuring the thickness of muscles, such as

the masseter and geniohyoid, without any known adverse effects when compared to other methods like Computed Tomography and Magnetic Resonance Imaging [13,14].

So far no studies had been reported in the literature which evaluated the effect of bite opening using anterior bite plane, on the thickness of masseter and geniohyoid muscles.

Hence this prospective clinical study was taken up to investigate the outcomes of anterior bite plane on masseter and geniohyoid muscle thickness.

## 2. MATERIALS AND METHODS

Data were collected from subjects who underwent fixed orthodontic treatment based on the inclusion criteria such as subjects in the age group of 16-24 years with a minimum of 50 percent of anterior deep bite. All subjects should be either horizontal to average skeletal pattern and also patients who required bite opening by extrusion of posteriors will be indicated as a part of their treatment plan.

14 subjects were allocated as a single group who were treated with fixed anterior bite plane (ABT).

## 2.1 Ultrasonographic Method

Patients were examined by using an Ultrasound scanner (Esaote MyLab Seven, Genova, Italy).

a. Masseter muscle area: The measurement was done at the thickest part of the masseter, close to the level of the occlusal plane, approximately in the middle of the mediolateral distance of the ramus. Imaging and measurements were performed bilaterally with the subjects in a supine position under two different conditions, when the teeth oocclude gently with the muscle in a relaxed position and during maximal clenching, with the masseter muscle contracted. The thickness of the masseter muscle was evaluated before and after deep bite correction [15,16] (Fig. 1).

Abiraj et al.; JPRI, 34(25B): 30-38, 2022; Article no.JPRI.85090

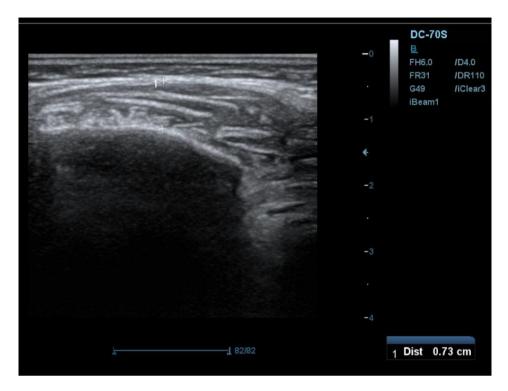

Fig. 1. Ultrasonography of masseter muscle

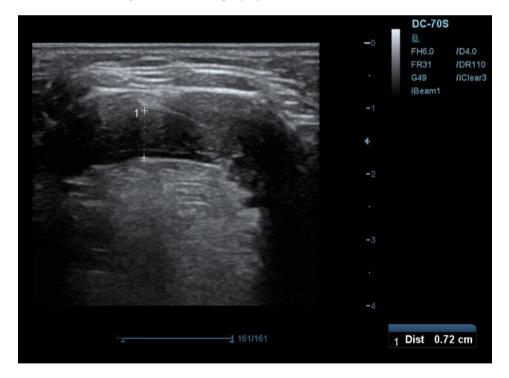

Fig. 2. Ultrasonography of geniohyoid muscle

**b.** Geniohyoid muscle area: The ultrasound transducer was held in alignment with the midline of the floor of the mouth and perpendicular to the lower chin surface of the patient. The fascial boundary of the geniohyoid

muscle was identified and measurement was done at the thickest part for evaluating thickness [17,18]. The thickness of the geniohyoid muscle was evaluated before and after deep bite correction (Fig. 2).

#### 2.2 Statistical Analysis

Inferential statistics included Paired t-test to check pre-operative and post-operative values. IBM SPSS-20 (IBM Company, Palo Alto, California, US) was used for the analyses of data at a significance level of P<0.05.

## 3. RESULTS

Table 1, Table 2 shows the effect of anterior bite plane (ABT) on masseter and geniohyoid muscle thickness.

When the overall change in the muscle thickness before and after treatment in the relaxed position was compared, the mean right masseter muscle thickness at T1 was  $8.39 \pm 0.85$  mm and at T2 was  $7.75 \pm 0.81$  mm which was statistically significant with a P-value of 0.000 (Graph 1).

When the overall change in the muscle thickness before and after treatment in relaxed position was compared, the mean left masseter muscle thickness at T1 was  $8.57 \pm 1.04$  mm and at T2 was  $8.00 \pm 1.16$  mm which was statistically

significant with a P-value of 0.000. Between the groups, with more reduction in Group 1 (Graph 2).

When the overall change in the muscle thickness before and after treatment in clenched position was compared, the mean right masseter muscle thickness before treatment was  $10.74 \pm 1.15$  mm and after treatment was  $10.17\pm 1.18$  mm which was statistically significant with P-value of 0.000 (Graph 3).

When the overall change in the muscle thickness before and after treatment in clenched position was compared, the mean left masseter muscle thickness before treatment was  $10.86 \pm 1.36$  mm and after treatment was  $10.25 \pm 1.51$  mm which was statistically significant with a P-value of 0.000 (Graph 4).

When the overall change in geniohyoid muscle thickness before and after treatment, mean geniohyoid muscle thickness before treatment was  $6.67 \pm 0.64$  mm and after treatment was  $7.21 \pm 0.64$  mm which was statistically significant with a P-value of 0.000 (Graph 5).

Table 1. Pre and	post values of all	parameters
------------------	--------------------	------------

		Mean	Std. Deviation	Std. Error Mean	
Pair 1	rel_pre_mmt_rt	8.68	1.137	.508	
	rel_pst_mmt_rt	7.68	1.145	.512	
Pair 2	rel_pre_mmt_lt	8.54	1.372	.614	
	rel_pst_mmt_lt	7.64	1.372	.614	
Pair 3	clen_pre_mmt_rt	10.72	1.399	.626	
	clen_pst_mmt_rt	9.86	1.350	.604	
Pair 4	clen_pre_mmt_lt	10.32	1.529	.684	
	clen_pst_mmt_lt	9.40	1.488	.666	
Pair 5	GMT_pre	6.58	.698	.312	
	GMT_POST	7.40	.693	.310	

Table 2. Difference between	pre and post treatmen	t values and their significance
-----------------------------	-----------------------	---------------------------------

		Paired differences		t	df	Sig. (2-
		Mean	Std. Deviation			tailed)
Pair 1	rel_pre_mmt_rt - rel_pst_mmt_rt	-1.000	.100	22.361	4	.000
Pair 2	rel_pre_mmt_lt - rel_pst_mmt_lt	-0.850	.100	19.650	4	.000
Pair 3	clen_pre_mmt_rt - clen_pst_mmt_rt	-0.860	.152	12.680	4	.000
Pair 4	clen_pre_mmt_lt - clen_pst_mmt_lt	-0.920	.045	46.000	4	.000
Pair 5	GMT_pre - GMT_POST	0.820	.045	-41.000	4	.000

Abiraj et al.; JPRI, 34(25B): 30-38, 2022; Article no.JPRI.85090

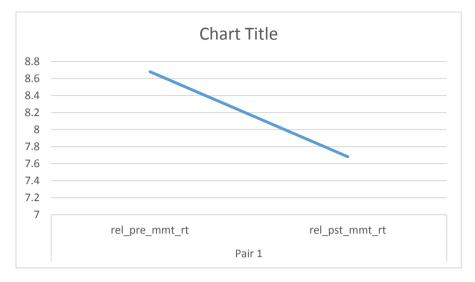

Graph 1. Graph indicating changes in right masseter muscle thickness in a relaxed position

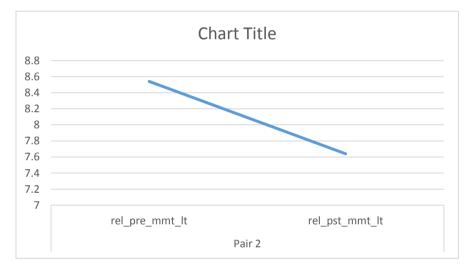

Graph 2. Graph indicating changes in left masseter muscle thickness in relaxed position

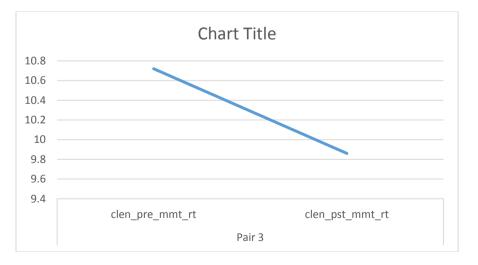

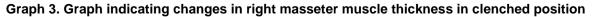

Abiraj et al.; JPRI, 34(25B): 30-38, 2022; Article no.JPRI.85090

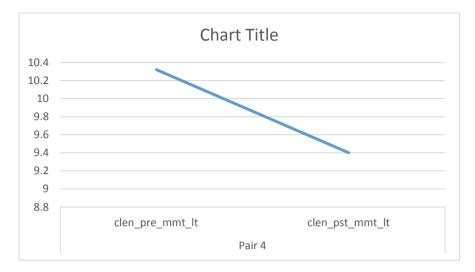

Graph 4. Graph indicating changes in left masseter muscle thickness in clenched position

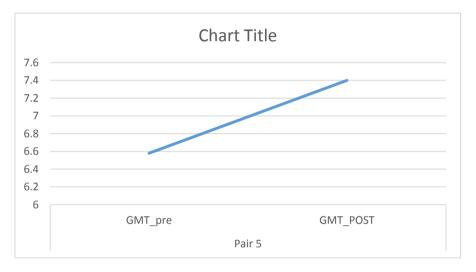

Graph 5. Graph indicating changes in geniohyoid muscle thickness

# 4. DISCUSSION

The purpose of the present study was to evaluate the effect of anterior bite plane and and its influence on masseter and geniohyoid muscle thickness.

Masseter muscle thickness was found to be reduced in all subjects treated with the anterior bite plane in both relaxed and clenched positions. The higher values obtained during contraction of the muscle compared to relaxation in this study is in agreement with those of previous studies by Kubota et al. [19]. Satiroglu et al. [20]. This disparity between the values in masseter muscle thickness during relaxation and during maximal clenching can be explained by the fact that during the contraction phase, the mandible will be elevated. This cause enlargement and thickening of the muscle fibres which may account for the observed higher thickness in the clenched state.

The right masseter muscle was thicker than that of the left during relaxation and contraction in all the subjects. This finding is in line with the findings of Chan et al. [21] and Satiroglu et al. [20] who reported that the right masseter muscle was much thicker than the left. A possible explanation could be that most of the participants in this study masticated on the right side of their mouth. Exercising the muscle has been known to increase its thickness and the bite force [10], and a significant positive correlation has been found between bite force magnitude and the thickness of the masseter muscle. This is also supported by the previous study of He et al. [22] who reported that reduced activity of the masseter muscle resulted in thin muscle fibres. However, a previous study by Raadsheer et al. [23] reported greater thickness on the left side, whereas Marquezin et al. [24] found no side differences in the thickness of the muscle in subjects with normal occlusion.

Determining which parameter of the masseter muscle is to be measured must be evaluated, as well as the imaging technique to be performed. In this sense, ultrasonography is more feasible, has a reduced cost and does not emit ionizing radiation, as compared to other imaging techniques such as scanning or magnetic resonance [25].

Individuals with reduced overbite tend to have thinner masseter muscle because the superficial masseter muscle is anteriorly inclined and obliquely oriented relative to the occlusal plane and has a superior positioning of its insertion on the mandible compared to deep overbite individuals who have vertically oriented masseter muscle [26].

Previous studies have reported a correlation between masseter muscle thickness and facial morphology. Regardless of gender, patients with a larger intergonial width and lower facial height tended to have a thicker masseter muscle [27].

The reduction in masseter muscle thickness after bite opening is in agreement with the results of previous studies by Weijs and Hillen, [28] Satıroglu F et al. [20] which showed that the masseter muscle is thicker in individuals with a short face who tend to have a deep overbite, and thinner in those with a long face who tend to have reduced overbite or an anterior open bite. The results of this study clearly indicated that the masseter muscle thickness reduced after bite opening.

It was observed that the greatest thickness of the masseter muscle is related to longer mandibular ramus, lower mandibular inclination and gonial angle less obtuse. Kubota et al found no statistically significant correlation between muscle thickness and anterior facial height [29].

Geniohyoid muscles play an important role during hyoid bone elevation. There was a positive correlation between geniohyoid muscle thickness and jaw-opening strength [30]. A correlation between geniohyoid muscle thickness and the movement of hyoid bone was found and results suggested that the geniohyoid muscle is a key muscle involved in the anterior movement of the hyoid bone [31,32,29].

Submental muscles that perform hyolaryngeal elevation can be easily evaluated with the ultrasonography. Knowing the thickness values of geniohyoid muscle can determine the changes brought by the anterior bite plane. It can also be used in the follow-up of treatment [33].

The activities of the suprahyoid muscles have been reported to be induced by contraction of tongue muscles. The tongue-strengthening exercise was useful to increase the muscle power of the geniohyoid [34].

The present study showed a statistically significant increase in the geniohyoid muscle thickness after bite opening. This could be due to the forward movement of the hyoid bone after bite opening. The results of this study clearly indicated that the geniohyoid muscle thickness increased after bite opening.

## **5. CONCLUSION**

Within the limitations of the present study, it can be concluded that,

- 1. Masseter muscle thickness reduced with the studied bite opening procedure with the anterior bite plane.
- 2. Geniohyoid muscle thickness increased with bite opening in subjects treated with the anterior bite plane.

#### DISCLAIMER

The products used for this research are commonly and predominantly use products in our area of research and country. There is absolutely no conflict of interest between the authors and producers of the products because we do not intend to use these products as an avenue for any litigation but for the advancement of knowledge. Also, the research was not funded by the producing company rather it was funded by personal efforts of the authors.

#### ETHICAL APPROVAL

The study was initiated after attaining Institutional ethical approval (27/2018/ISRRC) at Sri Hasanamba Dental College and Hospital, Karnataka, India.

## CONSENT

As per international standard or university standard, patients' written consent has been collected and preserved by the author(s).

## **COMPETING INTERESTS**

Authors have declared that no competing interests exist.

## REFERENCES

- 1. Ghafari JG, Macari AT, Haddad RV. Deep bite. Treatment options and challenges. Semin Orthod. 2013;19:253–266.
- Fattahi H, Pakshir H, Afzali Baghdadabadi N, Shahian Jahromi S. Skeletal and dentoalveolar features in patients with deep overbite malocclusion. J Dent (Tehran). 2014;11(6):629-38.
- 3. Parker CD, Nanda RS, Currier GF. Skeletal and dental changes associated with the treatment of deep bite malocclusion. Am J Orthod Dentofacial Orthop. 1995;107:382-393.
- 4. Martins RP. Early vertical correction of the deep curve of Spee. Dental Press J Orthod. 2017;22(2):118-125.
- Sreedhar C, Baratam S. Deep overbite a review. Ann Essences of Dent. 2009; 1:8.
- Olthoff LW, Van Der Glas W, Van Der Blit A. Influence of occlusal vertical dimension on the masticatory performance during chewing with maxillary splints. J Oral Rehabil. 2007;34:560-565.
- Lindauer SJ, Gay T, Rendell J. Effect of jaw opening on masticatory muscle EMGforce characteristics. J Dent Res. 1993;72: 51-55.
- 8. Elham S. J. Abu Alhaija, Ibraheem A. Al Mohammed E. Al Zo'ubi. Rousan. Hammad. Maximum Mohammad М. occlusal bite forces in Jordanian with different dentofacial individuals vertical skeletal patterns. Eur J Orthod. 2010;32(1):71-77.
- Koc D, Dogan A, Bek B. Bite force and influential factors on bite force measurements: A literature review. Eur J Dent. 2010;4(2):223.
- Al-Khateeb SN, Abu Alhaija ES, Majzoub S. Occlusal bite force change after orthodontic treatment with Andresen

functional appliance. Eur J Orthod. 2015; 37(2):142-6.

- Emshoff R, Bertram S, Strobl H. Ultrasonographic cross-sectional characteristics of muscles of the head and neck. Oral Surg Oral Med Oral Pathol Oral Radiol. 1999;87:93-106.
- 12. Kiliaridis S, Georgiakaki I, Katsaros C. Masseter muscle thickness and maxillary dental arch width. Eur J Orthod. 2003;25: 259-263.
- Emshoff R, Bertram S, Brandlmaier I, Scheiderbauer G, Rudisch A, Bodner G. Ultrasonographic assessment of local cross-sectional dimensions of masseter muscle sites: a reproducible technique? J Oral Rehab. 2002;29:1059-1062.
- Castelo PM, Gavião MB, Pereira LJ, Bonjardim LR. Masticatory muscle thickness, bite force, and occlusal contacts in young children with unilateral posterior crossbite. Eur J Orthod. 2007;29(2):149-56.
- Benington PC, Gardener JE, Hunt NP. Masseter muscle volume measured using ultrasonography and its relationship with facial morphology. Eur J Orthod. 1999; 21(6):659-70.
- Kiliaridis S, Kälebo P. Masseter Muscle Thickness Measured by Ultrasonography and its Relation to Facial Morphology. J Dent Res. 1991;70(9):1262-1265.
- Feng X, Cartwright MS, Walker FO, Bargoil JH, Hu Y, Butler SG. Ultrasonographic evaluation of geniohyoid muscle and hyoid bone during swallowing in young adults. Laryngoscope. 2015;125(8):1886-91
- Shimizu S, Hanayama K, Nakato R, Sugiyama T, Tsubahara A. Ultrasonographic evaluation of geniohyoid muscle mass in perioperative patients. Kawasaki Med J. 2016;42(2):47-56.
- Kubota M, Nakano H, Sanjo I, Satoh K. Maxillofacial morphology and masseter muscle thickness in adults. Eur J Orthod. 1998;20(5);535-542.
- 20. Satiroglu F, Arun T, Isik F. Comparative data on facial morphology and muscle thickness using ultrasonography. Eur J Orthod. 2005;27(6);562-567.
- Chan HJ, Woods M, Stellac D. Mandibular muscle morphology in children with different vertical facial patterns: A 3dimensional computed tomography study. Am J Orthod Dentofacial Orthop. 2008; 133(1):10.1-13.

Abiraj et al.; JPRI, 34(25B): 30-38, 2022; Article no.JPRI.85090

- 22. He T, Olsson S, Daugaard JR. Functional influence of masticatory muscles on the fibre characteristics and capillary distribution in growing ferrets (Mustela putonusfuro)—a histochemical analysis. Arch Oral Biol. 2004;49(12): 983-9.
- Raadsheer MC, van Eijden TM, van Ginkel FC, Prahl-Andersen B. Contribution of jaw muscle size and craniofacial morphology to human bite force magnitude. J Dent Res. 1999;78(1):31-42.
- 24. Marquezin MC, Andrade AS, Gameiro GH, Gaviao MB,Benington PMC. Evaluation of sexual dimorphism and the relationship between craniofacial, dental arch and masseter muscle characteristics in mixed dentition stage. Rev CEFAC. 2014;16(4):1231-8.
- 25. Fernandez MG, Nogueras JP, Anoro ET. Masseter Muscle Thickness Measured by Ultrasound as a possible Link with Sarcopenia, Malnutrition. J Diagnostics. 2021;11:154-159.
- Pepicelli A, Woods M, Briggs C. The mandibular muscles and their importance in orthodontics: A contemporary review. Am J Orthod Dentofacial Orthop. 2005; 128(6):774-80.
- 27. Park K M, Choi E, Kwak E J,Kim S.The relationship between masseter muscle thickness measured by ultrasonography and facial profile in young Korean adults. Imaging Sci Dent. 2018;48(3):213–221.

- Weijs W A, Hillen B. Relationships between masticatory muscle Cross-section and skull shape. J Dent Res. 1984;63(9): 1154-7.
- 29. Durao A, Morosolli A, Brown J. Masseter muscle measurement performed by ultrasound: Aa systematic review. Dentomaxillofac Radiol. 2017;46(6):201-209.
- Miura Y, Nakagami G, Tohara H, Ogawa N, Sanada H. The association between jaw-opening strength, geniohyoid muscle thickness and echo intensity measured by ultrasound. Med Ultrason. 2020;22(3):299-304.
- 31. Bibby R, Preston C. The hyoid triangle. Am J Orthod. 1981;80(1):92-97.
- 32. Jose NP, Shetty S, Mogra S, Shetty VS, Rangarajan S, Mary L. Evaluation of hyoid bone position and its correlation with pharyngeal airway space in different types of skeletal malocclusion. Contemp Clin Dent. 2014; 5(2):187-189.
- 33. Uysal E, Ozturk M, Erdur O. Measurement of the thickness of submental muscles by ultrasonography in healthy children. J Ent Updates 2021; 11(3):174-179.
- 34. Yano J, Yamamoto-Shimizu S, Yokoyama T, et al. Effects of tongue-strengthening exercise on the geniohyoid muscle in young healthy adults. Semantic Scholar. 2020;35:110–116.

© 2022 Abiraj et al.; This is an Open Access article distributed under the terms of the Creative Commons Attribution License (http://creativecommons.org/licenses/by/4.0), which permits unrestricted use, distribution, and reproduction in any medium, provided the original work is properly cited.

Peer-review history: The peer review history for this paper can be accessed here: https://www.sdiarticle5.com/review-history/85090